# CONCOMITANT ACTIVE PULMONARY TUBERCULOSIS AND LEPROMATOUS LEPROSY WITH TYPE- II LEPRA REACTION IN SAME PATIENT

D. Pradyut Waghray<sup>1</sup>, Venkateswara Reddy Tummuru<sup>2</sup>, A.N.V. Koteswara Rao<sup>3</sup>, V. Veena Reddy<sup>4</sup>

#### **HOW TO CITE THIS ARTICLE:**

D Pradyut Waghray, Venkateswara Reddy Tummuru, ANV Koteswara Rao, V Veena Reddy. "Concomitant active pulmonary tuberculosis and lepromatous leprosy with type- II lepra reaction in same patient". Journal of Evolution of Medical and Dental Sciences 2013; Vol2, Issue 36, September 9; Page: 6880-6885.

**ABSTRACT**: Leprosy and tuberculosis are two common diseases in India. Tuberculosis is more common in Mahabubnagar dist, Andhrapradesh. The concomitant occurrence of both tuberculosis and leprosy in a single individual are not an uncommon clinical condition but is being reported infrequently in literature. We report a rare case of active pulmonary tuberculosis with active leprosy in a type 2 diabetic patient

**KEYWORDS:** Tuberculosis, Leprosy, pneumothorax, coinfection

**INTRODUCTION**: Leprosy is a chronic granulomatous disease principally affecting the skin and peripheral nervous system, caused by Mycobacterium leprae. The concomitant occurrence of both tuberculosis and leprosy in a single individual are not an uncommon clinical condition but is being reported infrequently in literature [1]. The infrequent occurrence of both tuberculosis and leprosy is based on the transmission dynamics of both infections.[2,3] The higher reproductive rate of Tubercle bacilli as compared to Lepra bacilli and degree of cross immunity within an individual do not allow both infections to occur simultaneously but there have been sporadic reports of coexistence of tuberculosis and leprosy in the same patients. The prevalence of tuberculosis is estimated to be 4.0 and 16.0 per thousand for bacteriologically and radiologically active tuberculosis cases respectively, while the national prevalence rate of leprosy in India is 0.88/10,000[4]. We report a case of pulmonary tuberculosis with active lepromatous leprosy with type 2 lepra reaction in a single individual type 2 diabetes.

CASE REPORT: A 45 yr old male, agricultural laborer presented in the casualty with sudden onset of right sided pleuritic chest pain, shortness of breath grade3 since 1 hr. H/O cough with sputum, purulent, greenish color, foul smelling, low grade fever more during evening hrs, loss of appetite, loss of weight since 2 months. Patient was various antibiotics since 2 months, not improved symptomatically. No h/o similar complaints in the past. Past history was unremarkable. Diagnosed as diabetic 10days back, on oral hypoglycemic drugs. Not a smoker & alcoholic. Clinical examination revealed right sided pneumothorax, with Spo2 55% @ room air,90% with 10 lts of O2,respiratory rate 38/min and blood pressure was 90/60mm of Hg. Before admission Chest X-ray suggestive of left upper, mid zone infiltrations with right mid zone cavity [Fig.1]. After admission Chest X-ray suggestive of right sided tension pneumothorax with shift of mediastinum to left side [Fig.1a]. Immediately closed tube thoracostomy was done. Routine investigations Fasting & post prandial blood sugars were high with HbA1c of 13.4. The next day chest X-ray partially expanded lung, with a cavity, I.C.D insitu [Fig.1b]. Noted fluid in the I.C.D, which was sent for investigations. Protein

4.5gr/dl, sugar 90 mg/dl, Adenosine deaminase 106 U/L, and 2+ positive for A.F.B. Sputum for A.F.B under RNTCP is 3+ve (2 samples). Started A.T.T under Cat 1 [2(H, R, Z, E) 3] and on inj. H. Mixtard.

After 15 days of A.T.T pt not improved symptomatically, air leak persisting but drain decreased. Observed multiple, erythematous, transient, painful nodules all over the body [Fig.2a, b, c]. Advised slit skin smear after discussing with Dermatologist, which was Positive for M. Leprae bacilli (5%H2SO4) [Fig.3].

And there is thenar muscle wasting, loss of eye brows. etc. started on Tab. Dapsone 100mg once a day, Tab. Clofazimine 100mg thrice a day, Tab. Prednisolone 10 mg twice a day. After 5 days of treatment all the skin lesions subsided and patient improved symptomatically. And steroids tapered.

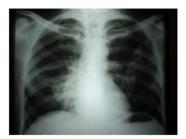

Fig.1 revealed left upper, mid zone infiltrations with right mid zone cavity

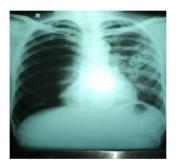

Fig.1 a. revealed right hypertranslucency, loss of lung markings, collapsed lung border with shift of mediastinum to left side s/o massive pneumothorax.

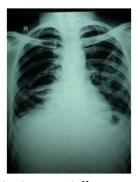

Fig 1 b. revealed ICD insitu, partially expanded lung with cavity.

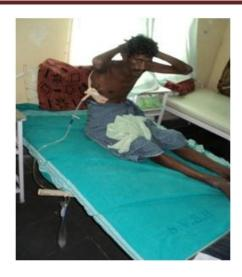

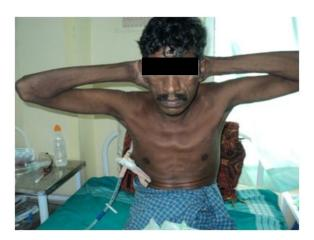

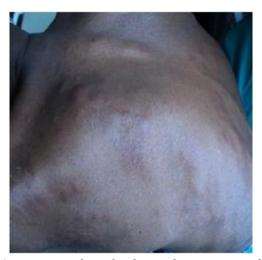

Fig.2 a, b, c revealed ICD insitu with multiple erythematous nodules all over the body

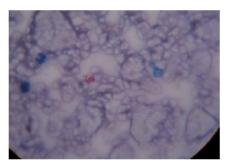

Fig. 3- shows A.F.B

Pleural fluid for A.F.B c & s grown M. Tuberculosis bacteria sensitive to all first line drugs (sent because of large cavity & pt is diabetic).

Thus a final diagnosis of Sputum positive pulmonary tuberculosis with concomitant Lepromatous leprosy with type-II lepra reaction was made.

**DISCUSSION:** Leprosy and tuberculosis continue to be prevalent in our country. Prevalence of tuberculosis is estimated to be 4.0 and 16.0 per thousand for bacteriologically and radiologically active tuberculosis cases respectively, while the national prevalence rate of leprosy in India is 0.88/10,000.

[4] The great attention about leprosy and tuberculosis coinfection was carried out by Chaussinand in 1948, and concluded that the prevalence of leprosy was inversely related with the prevalence of tuberculosis.

The principal means of transmission of both leprosy and tuberculosis is by aerosol spread. The incubation period in leprosy varies from six months to 40 years or longer, while in case of tuberculosis it is only four weeks.

Review of literature suggest that the occurrence of leprosy and tuberculosis coinfection first time reported by Relvich AL et al. in 1954 and strongly argued that association of tuberculoid form of leprosy with tuberculosis was uncommon.[5] Gajwani[6] et al. 1968 and Gupta[7] et al. 1971, reported the association of tuberculoid type of leprosy with tuberculosis. This was further supported by Agnihotri MS et al, in 1974, who documented three cases of tuberculoid leprosy with tuberculosis[8] and Nigam P et al, (1979), who documented two cases of tuberculoid leprosy in association with tuberculosis.[9] On the other hand, most of the cases of tuberculosis were associated with lepromatous leprosy followed by borderline lepromatous leprosy.

The duration of gap between the development of leprosy and tuberculosis varied between two months to 10–15 years, [9, 10] the study with largest data showed gap duration of about 10-15 years, where duration of tuberculosis in most of the cases was within six months present. Only two cases of tuberculosis were found to occur earlier than leprosy, [8, 10] where as one study concluded that tuberculosis can occur during full spectrum of leprosy. [11]. In our case it is both active Pulmonary tuberculosis with Lepromatous Leprosy.

It is well known that tuberculosis infection can develop with certain risk factors likes HIV infection, low socioeconomic status, silicosis, diabetes mellitus, gastrectomy, renal failure, organ transplant; these have been incorporated in the risk stratification in tuberculosis guideline[12]. There are also other purported risk factors such as smoking; rheumatic disorders and use of low dose immunosuppressive agents or glucocorticosteroids but substantive epidemiological data about

these risk factors factor tuberculosis are scarce.[13] In case of leprosy, corticosteroids are used primarily in the treatment of type I (reversal) reactions and type II reactions and silent neuropathy. Chandrashekhar et al. (2000), reported development of pulmonary tuberculosis after corticosteroid intake in two cases of leprosy.[14] Agarwal et al. (2000), reported a case of leprosy and tuberculosis coinfection in a patient of renal transplant recipient and who had taken prednisolone, azathioprine and cyclosporine for more than nine years[10] case, he received (but in our case it is both active pulmonary tuberculosis and Lepromatous Leprosy, in a recently diagnosed diabetic, never on immunosuppressive drugs, steroids, HIV-N.R, HBsAg-NEG,). In leprosy, majority of the cases reported were pulmonary tuberculosis, while in two cases of extra-pulmonary tuberculosis (tuberculosis of larynx [15] and cutaneous tuberculosis [16]) were reported.

Diagnosis of leprosy was established in majority by slit skin smear but diagnosis by nasal smear and histopathological examination was also reported (while in present case by slit skin smear only). Most common findings on chest radiographs were bilateral infiltrates with cavities [8, 9, 11, 14, 17] (as in our present case it is right mid zone cavity-->pneumothorax). Sputum smear for AFB was positive in majority of the cases with available data [8, 9, 10, 14, 17] (as in present case sputum & pleural fluid also positive for AFB).

Available data among the cases of leprosy with tuberculosis had lepra reaction including one of the author, in which one of them had type-II lepra reaction (ENL)[14] while one was type-I reversal reaction[18] (while in present case it was Type-II lepra reaction). Management of tuberculosis in leprosy coinfection does not change; with the same WHO treatment categorization i.e. Cat-I or Cat-II or DOTS plus if MDR

**CONCLUSION:** It is very important to screen out the clinical features of Leprosy with any skin lesions (as in our case) in each and every patient of tuberculosis to prevent the complications.

#### **REFERENCES:**

- 1. Prasad R, Verma SK, Sing R, Hosmane G. Concomitant tuberculosis and leprosy. Lung India.2010; 27:19–23. [PMC free article] [PubMed]
- 2. Chaussinand R. Tuberculose et lepre, maladies antagoniques. Int J Lepr. 1948; 16:431–8.
- 3. Long ER. Antagonism among diseases. Int J Lepr. 1966; 34:316–9.
- 4. WHO. Current Leprosy prevalence in India. Factsheet. 2006
- 5. Relvich AL. The treatment of tuberculosis in leprosy patients. Lepr Rev. 1954; 25:179–86. [PubMed]
- 6. Gajwani BW, Verma BS Marwaha RK Pande RS. Leprosy and tuberculosis. J Ass Phy Ind. 1968; 16:563.
- 7. Gupta MC, Prasad M. Associated infection of pulmonary tuberculosis and leprosy. Indian J Med Sci. 1971; 25:183–5. [PubMed]
- 8. Agnihotri MS, Rastogi S, Agarwal RC. Tuberculosis and leprosy. Ind J Tub. 1973; 20:136–137.
- 9. Nigam P, Dubey AL, Dayal SG, Goyal BM, Saxena HN, Samuel KC. The association of leprosy and pulmonary tuberculosis. Lepr India.
- 10. Agarwal DK, Mehta AR, Sharma AP, Sural S, Kumar A, Mehta B, et al. Coinfection with leprosy and tuberculosis in a renal transplant recipient. Nephrol Dial Transplant. 2000; 15:1720–1. [PubMed]

- 11. Kumar B, Kaur S, Kataria S, Roy SN. Concomitant occurrence of leprosy and tuberculosis-A clinical, bacteriological and radiological evaluation. Lepr India. 1982; 54:671–6. [PubMed]
- 12. Jick SS, Lieberman ES, Rahman MU, Choi HK. Glucocorticoid use, other associated factors, and the risk of tuberculosis. Arthritis and Rheumatism (Arthritis Care and Research) 2006; 55:19–26. [PubMed]
- 13. Targeted tuberculin testing and treatment of latent tuberculosis infection: Joint statement of the American Thoracic Society and the Centers for Disease Control and Prevention. Am J Respir Crit Care Med. 2000; 161:S221–47. [PubMed]
- 14. Sreeramareddy CT, Menezes RG, Kishore PV. Concomitant age old infections of mankind tuberculosis and leprosy: A case report. J Med Case Reports. 2007; 1:43. [PMC free article] [PubMed]
- 15. Inamadar AC, Sampagavi VV. Concomitant occurrence of leprosy, cutaneous tuberculosis and pulmonary tuberculosis—a case report. Lepr Rev. 1994; 65:282–4. [PubMed]
- 16. Flanagan PM, McIlwain JC. Tuberculosis of the larynx in a lepromatous patient. J Laryngol Otol. 1993; 107:845–7. [PubMed]
- 17. Srilakshmi MA, Amit H, Lal J, Raveendranath S, Pais N. Concomitant infection with pulmonary tuberculosis and lepromatous leprosy. J Assoc Physicians India. 2003; 51:528–9. [PubMed]
- 18. Lee HN, Embi CS, Vigeland KM, White CR., Jr Concomitant pulmonary tuberculosis and leprosy. J Am Acad Dermatol. 2003; 49:755–7. [PubMed]
- 19. Lee HN, Embi CS, Vigeland KM, White CR., Jr Concomitant pulmonary tuberculosis and leprosy. J Am Acad Dermatol. 2003; 49:755–7. [PubMed]

#### **AUTHORS:**

- 1. Pradyut Waghray
- 2. Venkateswara Reddy Tummuru
- 3. A.N.V. Koteswara Rao
- 4. V. Veena Reddy

#### **PARTICULARS OF CONTRIBUTORS:**

- Professor and H.O.D, Department of Pulmonary Medicine, S.V.S. Medical College and Hospital, Mahabubnagar, Andhra Pradesh.
- 2. Post Graduate, Department of Pulmonary Medicine, S.V.S. Medical College and Hospital, Mahabubnagar, Andhra Pradesh.
- 3. Associate Professor, Department of Pulmonary Medicine, S.V.S. Medical College and Hospital, Mahabubnagar, Andhra Pradesh.

4. Post Graduate, Department of Pulmonary Medicine, S.V.S. Medical College and Hospital, Mahabubnagar, Andhra Pradesh.

# NAME ADRRESS EMAIL ID OF THE CORRESPONDING AUTHOR:

Dr. Pradyut Waghray,
Department of Pulmonary Medicine,
S.V.S. Medical College and Hospital,
Mahabubnagar – 509002, Andhra Pradesh.
Email – pradyut\_waghray@rediffmail.com
drvenkat14@gmail.com

Date of Submission: 15/08/2013. Date of Peer Review: 19/08/2013. Date of Acceptance: 28/08/2013. Date of Publishing: 03/09/2013