

## CASE REPORT

### HERLYN-WERNER- WUNDERLICH SYNDROME (HWW SYNDROME): A CASE REPORT

Pallavi S. Vishwekar<sup>1</sup>, Ganpat Sawant<sup>2</sup>, Gaurav Desai<sup>3</sup>

#### HOW TO CITE THIS ARTICLE:

Pallavi S. Vishwekar, Ganpat Sawant, Gaurav Desai. "Herlyn-Werner- Wunderlich Syndrome (HWW Syndrome): A Case Report". Journal of Evolution of Medical and Dental Sciences 2015; Vol. 4, Issue 70, August 31; Page: 12259-12261, DOI: 10.14260/jemds/2015/1768

**INTRODUCTION:** Congenital anomalies of the mullerian duct system can result in various urogenital anomalies and, Herlyn Werner Wunderlich syndrome (HWW syndrome) is one such rare anomaly.

This syndrome is characterized by uterus didelphys with blind hemi vagina and ipsilateral renal agenesis.<sup>1</sup> It is also known as OHVIRA (Obstructed Hemi vagina with Ipsilateral Renal Anomaly) syndrome.<sup>2</sup> Mullerian anomalies are frequently associated with renal anomalies, the incidence ranges from 0.2 to 7.4%.<sup>3</sup> Diagnosis of this condition is rarely made in prepubertal girls, and rather it is diagnosed after menarche. Common clinical presentation is pelvic pain shortly after menarche with an associated vaginal or pelvic mass.<sup>4</sup> This triad of obstructed hemi vagina, uterus didelphys and ipsilateral renal agenesis was first reported in 1950.<sup>5</sup>

The embryonic origin of HWW syndrome is not known, but early and accurate diagnosis of this condition is needed to enable treatment at an early stage. Surgery can provide relief from pelvic pain and preserve fertility by preventing endometriosis. Abdominal ultrasound and MRI help in the diagnosis. However, MRI has been considered as the imaging modality of choice.

**CASE REPORT:** A 13 years old girl presented to the department with complaints of pain in abdomen and dysmenorrhea since last 3 months. She had attained menarche 3 months back after which she had irregular bleeding with increasing dysmenorrhea and lower abdominal pain.

On examination, patient was thin built with normal height for her age. General examination showed absence of pallor. Abdomen was soft and there was no tenderness or palpable lump. Local examination was normal. Hymen was intact and her secondary sexual characters were developed as per age Tanner stage 3. MRI was done which was suggestive of uterus didelphys with left hematocolpos extending into left endocervical canal, renal agenesis and compensatory right renal hypertrophy.

Patient was admitted and examined under anesthesia with diagnostic laparoscopy was planned. Per speculum examination revealed a normal vagina with normal cervix on right side and high up in the vaginal on left side a tense bulge was seen. Per vaginal examination showed a tense bulge of approximately 4x4cm.

A transverse incision of 1.5cm was taken over the left bulge and approximately 200ml chocolate colored fluid was drained suggestive of hematocolpos. A normal cervix was visualized inside. Laparoscopy was done and findings were suggestive of two normal size uteri with band connecting the two. The two bilateral ovaries were normal as were both fallopian tubes. There were few endometriotic lesions in the pelvis. The patient withstood the surgery well and was discharged on day 3.

## CASE REPORT

**DISCUSSION:** HWW syndrome is a type of mullerian duct anomalies (MDA) associated with mesonephric duct mal development. MDA results due to agenesis, defective ventral or lateral fusion or resorption failure of mullerian duct.<sup>6</sup> this syndrome comes under class III of American Fertility Association (AFS) classification.

It is usually discovered at puberty with dysmenorrhea, increasing pelvic pain and palpable mass which is due to retained long standing menstrual flow. It can also rarely be seen in patients with primary infertility when the vaginal septum is incomplete.<sup>7</sup> Some patients present with complications like pyohematocolpos, pyosalpinx or peritonitis and long term complications including endometriosis, pelvic adhesion and infertility.<sup>8</sup>

For diagnosis, ultrasonography can be used as primary modality that can show utero vaginal duplication, hematocolpos or hematometra and absent ipsilateral kidney. However, MRI has been considered accurate imaging method for diagnosis.<sup>9</sup>

**CONCLUSION:** The diagnosis of this syndrome is difficult due to its rarity and high index of suspicion is required for its diagnosis. Early detection in teenage girls is important as immediate surgical resection of the vaginal septum obstructing the outflow tract can provide pain relief as well as prevent further complications that may lead to infertility.

**Figure 1:** Laparoscopic image suggestive of two uteri with a band like structure connecting the two and endometriotic patches in pouch of Douglas. Bilateral fallopian tubes and ovaries appear normal.



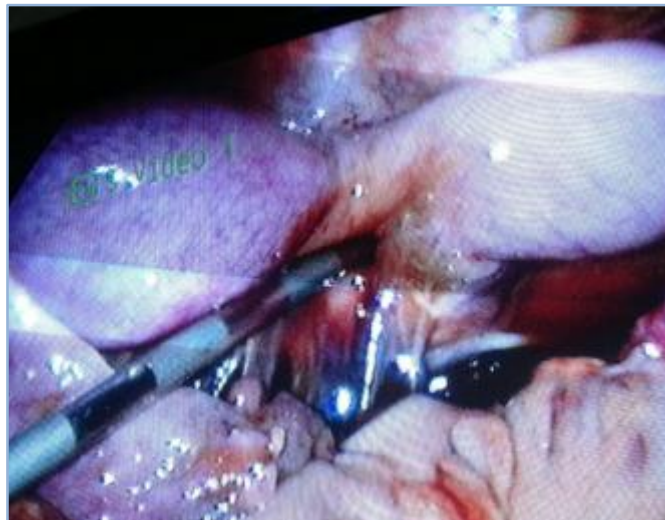

Figure 1

### REFERENCES

1. Sarac A, Demir MK. Herlyn-Werner-Wunderlich syndrome: a rare cause of infertility. *Eur Radiol.* 2009; 19:1306-1308.
2. Bajaj SK, Misra R, Thukral BB, Gupta R. OHVIRA: Uterus didelphys, blind hemi vagina and ipsilateral renal agenesis: Advantage MRI. *J Hum Reprod Sci.* 2012; 5:67-70.
3. Candiani GB, Fedele L, Candiani M. Double uterus, blind hemi vagina, and ipsilateral renal agenesis: 36 cases and long-term follow-up. *Obstet Gynecol.* 1997; 90:26-32.

## CASE REPORT

4. Jindal G, Kachhawa S, Meena GL, Dhakar G. Uterus didelphys with unilateral obstructed hemi vagina with hematometrocolpos and hematosalpinx with ipsilateral renal agenesis. J Hum Reprod Sci. 2009; 2(2): 87-89.
5. Embrey MP. A Case of Uterus Didelphys with Unilateral Gynatresia. Br Med J. 1950; 1:820-821.
6. Orazi C, Lucchetti MC, Schingo PM, Marchetti P, Ferro F. Herlyn-Werner-Wunderlich syndrome: uterus didelphys, blind hemi vagina and ipsilateral renal agenesis. Sonographic and MR findings in 11 cases. Pediatr Radiol. 2007; 37: 657-665.
7. Park NH, Park HJ, Park CS, Park S II. Herlyn-Werner-Wunderlich Syndrome with Unilateral Hemi vaginal Obstruction, Ipsilateral Renal Agenesis, and Contralateral Renal Thin GBM Disease: A Case Report with Radiological Follow Up. Journal of the Korean Radiological Society, 2010; 62, 383-388.
8. Zurawin RK, Dietrich JE, Heard MJ, Edwards CL. Didelphic uterus and obstructed hemi vagina with renal agenesis: case report and review of the literature. J Pediatr Adolesc Gynecol. 2004; 17: 137-141.
9. Mirkovic L, Mirkovic D, Magnetic resonance imaging in evaluation of uterus didelphys with obstructed hemi vagina and ipsilateral renal agenesis: a case report. Arch Gynecol obstet 2007; 274: 246-247.

### AUTHORS:

1. Pallavi S. Vishwekar
2. Ganpat Sawant
3. Gaurav Desai

### PARTICULARS OF CONTRIBUTORS:

1. Assistant Professor, Department of Obstetrics and Gynaecology, Dr. D.Y. Medical College, Nerul, Navi Mumbai.
2. 3<sup>rd</sup> Year Resident, Department of Obstetrics and Gynaecology, Dr. D.Y. Medical College, Nerul, Navi Mumbai.

### FINANCIAL OR OTHER

**COMPETING INTERESTS:** None

3. Professor and HOD, Department of Obstetrics and Gynaecology, Dr. D.Y. Medical College, Nerul, Navi Mumbai.

### NAME ADDRESS EMAIL ID OF THE CORRESPONDING AUTHOR:

Dr. Pallavi S. Vishwekar,  
Flat B 606, Sea Queen Excellency,  
Plot No. 63 to 65,  
Sector 44A Seawoods, Nerul (West),  
Navi Mumbai-400706, Maharashtra.  
E-mail: drpallavibasapure@gmail.com

Date of Submission: 14/08/2015.  
Date of Peer Review: 17/08/2015.  
Date of Acceptance: 25/08/2015.  
Date of Publishing: 31/08/2015.