

CASE REPORT

ETHMOIDAL SINUS PLASMACYTOMA WITH INTRACRANIAL EXTENSION: A CASE REPORT WITH CLINICAL AND RADIOLOGICAL FEATURES

Naveen Meena¹, Bhawna Solanki², Rachit Harjai³, Puneet Yadav⁴, Hemant Kumar Mishra⁵

HOW TO CITE THIS ARTICLE:

Naveen Meena, Bhawna Solanki, Rachit Harjai, Puneet Yadav, Hemant Kumar Mishra. "Ethmoidal sinus plasmacytoma with intracranial extension: a case report with clinical and radiological features". Journal of Evolution of Medical and Dental Sciences 2013; Vol. 2, Issue 47, November 25; Page: 9106-9111.

ABSTRACT: Plasmacytoma is a neoplastic proliferation of plasma cells that may manifest as multiple myeloma, primary amyloidosis, or monoclonal gammopathy of unknown significance. Plasmacytoma may be primary or secondary to disseminated multiple myeloma and may arise from osseous (medullary) or non-osseous (extramedullary) sites. Primary extramedullary plasmacytoma can be solitary or multiple¹. The International Myeloma Working Group in 2003 recognized a separate classification of plasmacytomas that occur as multiple sites of disease in soft tissue, bone, or both soft tissue and bone as multiple solitary plasmacytoma. Primary extramedullary plasmacytoma is rare, accounting for only 4% of all plasma cell tumors. Here we report a rare case of extra medullary ethmoidal sinus plasmacytoma with intracranial extension with its clinical, radiological and histological features.

KEY WORDS: Extramedullary Plasmacytoma, Ethmoidal, Intracranial extension.

INTRODUCTION: Plasmacytoma is a mass of neoplastic monoclonal plasma cells. It is classified into medullary (arising in bone) or extramedullary (arising in soft tissue) depending on its origin. Extramedullary plasmacytoma (EMP) represents 4% of all plasma cell tumors², 1% of all head and neck malignancies and 0.4% of upper respiratory tract malignancies³. Eighty percent of them affect the head and neck⁴. The main sites of involvement are the nasal cavity, paranasal sinuses, nasopharynx and the oral cavity. Men are affected 3 times more than women⁵ with average age presentation of 60-70 years⁶. Local lymph node affection occurs in 10 to 20 % of extramedullary plasmacytoma⁷. Metastasis occurs in 35 to 50% of cases⁸. It should be differentiated from other destructive diseases in the maxillary sinus such as olfactory neuroblastoma, lymphoma, anaplastic carcinoma and metastatic tumors¹². Extramedullary plasmacytomas are highly radiosensitive, so radiotherapy is the best choice of treatment². Long - term follow up is mandatory, as local recurrence and dissemination can occur many years after the original lesion has been treated¹³. Chemotherapy may be added to treatment if there is recurrence of metastasis. Here we report a rare case of solitary EMP in the Ethmoid sinus with intracranial extension.

CASE REPORT: A 60 years old patient presented in medicine OPD of our institute with history of single episode of generalized tonic clonic seizure and nasal bleeding since last 15 days. He also had history of left sided facial swelling and upper eye lid partial closure for three months. On examination his general condition was good, vitals were stable. Respiratory and cardiovascular systems were clinically normal.

CT scan of Head and PNS showed 6 x 5cm sized, soft tissue density, heterogeneously enhancing mass, occupying left ethmoid sinus extending in to the frontal sinus, with destruction of lamina papyracea and cribriform plate on both sides with intra-orbital and intracranial extension. A

CASE REPORT

non enhancing white matter hypodensity in left frontal lobe was also seen, suspicious of brain parenchymal involvement in the frontal region.

MRI of PNS and Brain was performed which revealed 6 x 5 x 3cm sized, well defined mass lesion of altered signal intensity appearing heterogeneously hyperintense on T2W and FLAIR images, involving the ethmoid and frontal sinuses with intracranial extension and involvement of frontal lobe parenchyma with perilesional edema.

MR Spectroscopy revealed raised Choline peak at the site of lesion in ethmoid sinus and intracranially indicating malignant neoplasm.

Histopathological examination revealed; cells positive for CD138 and EMA but negative for CD19. Morphology favours plasma cell neoplasm with very low KI67. Patient underwent multiple cycles of chemotherapy after which there was resolution of the mass lesion.

DISCUSSION: Dalrymple and Bence-Jones first identified plasma dyscrasias in 1846 when they described a condition with diffuse bone pain and marked proteinuria. However, it was not until 1873 when Rustizky et al successfully recognized it as a distinct histopathologic entity: multiple myeloma. Since then, this plasma cell neoplasm has been classified into one of three categories: the disseminated form, multiple myeloma, and the localized forms of medullary and extramedullary plasmacytomas. The last variant, solitary extramedullary plasmacytoma (SEP), accounts for less than 2% of all neoplastic plasma dyscrasias and occurs in any part of the body, especially in the head and neck¹⁵. Nevertheless, this rare tumour represents only less than 1% of all malignancies in the head and neck region¹⁶. About 75–80% of these tumours originate in the submucosa of the upper aerodigestive tract; of these, 75% involve the nasal tract¹⁵⁻¹⁷. Solitary extramedullary plasmacytoma of the paranasal sinuses are uncommon and are of B lymphocyte origin⁴. The lesions are characteristically multiple, punched out and osteolytic. Localised growth of multiple myeloma occurs in 5% of cases¹⁸. Intracranial growth has rarely occurred; the incidence given in the literature is 0.03% to 0.7%^{18,19}.

The clinical presentation includes asymptomatic meningeal involvement²⁰, encephalopathy^{21,22}, cranial nerve palsies^{23,24,25,26,27}, neuropathy^{28,29}, convulsions or hemiparesis³⁰, obstruction of the superior sagittal sinus³¹ or features of increased intracranial pressure and possibly uncal herniation^{26,31}. Spontaneous haemorrhage into the tumour has been reported, may be related to increased vascularity of the lesion, or the bleeding diathesis associated with the disease^{32,29}.

Its diagnosis depends on histology and by immunocytochemistry⁹. EMP microscopically consists of sheets of plasma cells which may be monomorphous or pleomorphic¹⁰. By immuno-histochemical demonstration of one light chain monoclonal staining and one heavy chain class, most EMP can be differentiated from reactive plasma cell infiltrates with polyclonal staining¹⁰. It is divided into 3 grades according to its cellular atypia into low, intermediate and high grade¹¹. Multiple myeloma should be excluded by serum and urine protein electrophoresis and immuno-electrophoresis, skeletal survey, bone scan and marrow biopsy⁵.

Radiologically, the most characteristic features include osteolytic lesions on plain skull X-ray, without evidence of bone erosion³⁴. On CT scan the lesion is slightly hyperdense with homogenous enhancement following injection of contrast material^{19,32,27,33}. Angiographic studies show a highly

CASE REPORT

vascular lesion^{19,27}. Treatment of multiple myeloma has included chemotherapy^{25,34,32}, radiotherapy^{23,24}, the administration of alpha interferon²⁰, and surgical removal^{19,27}.



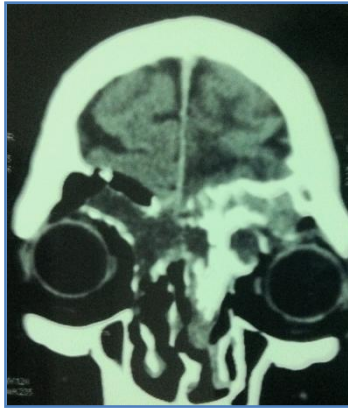

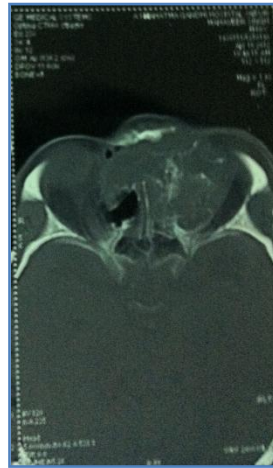

Fig. 1 & 2: Coronal CT image in brain window and Axial image in bone window shows ethmoido-nasal, heterogeneous, soft tissue density mass with destruction of lamina papyracea and cribriform plate on both sides with intra-orbital and intracranial extension.

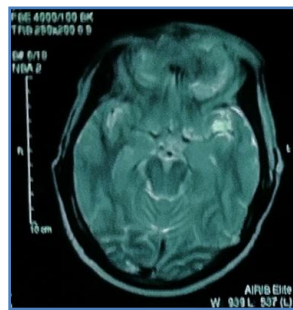

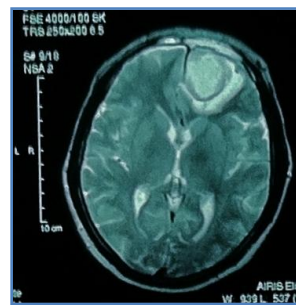

Fig. 3 & 4: Axial T2W images reveal ethmoido-nasal lesion of altered signal intensity appearing heterogeneously hyperintense with intracranial extension and involvement of frontal lobe parenchyma with perilesional edema.

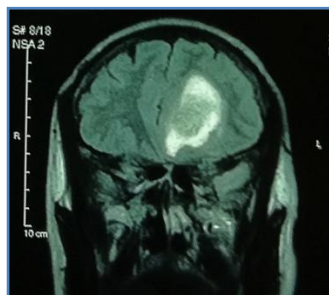

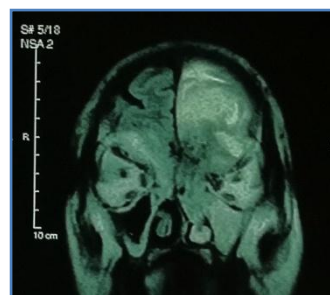

Fig. 5 & 6: Coronal FLAIR images show heterogeneous area of altered signal intensity seen involving the ethmoid sinus and nasopharynx with intracranial extension involving frontal lobe parenchyma on left side with perilesional edema.

CASE REPORT

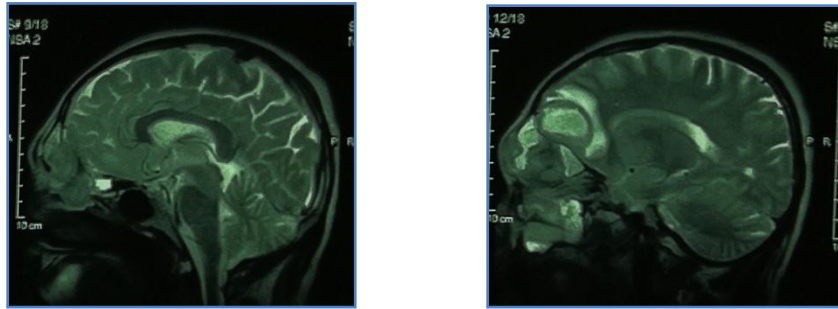

Fig. 7 & 8: Sagittal T2W images reveal ethmoido-nasal lesion of altered signal intensity appearing heterogeneously hyperintense with intracranial extension and involvement of frontal lobe parenchyma with perilesional edema.



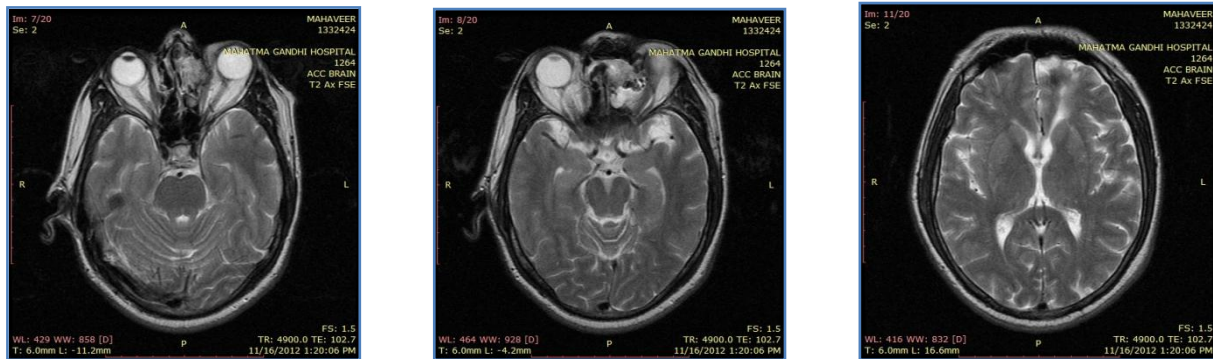

Fig. 9, 10 & 11: Post Chemotherapy, Axial T2W images reveal significant reduction in size of the ethmoido-nasal-intracranial lesion.

REFERENCES:

1. Alexiou C, Kau RJ, Dietzfelbinger H, et al. Extramedullary plasmacytoma: tumor occurrence and therapeutic concepts. *Cancer* 1999; 85:2305-2314.
2. Batsakis JG: Plasma cell tumours of the head and neck. *Annals of Otology, Rhinology and Laryngology* 1983; 92:311-3.
3. Webb H, Harrision E, Massen J, Remine W: Solitary extramedullary myeloma of the upper part of the respiratory tract and oropharynx, *Cancer* 1962: 1142-55.
4. Kapadia SB, desai U, and cheng VS: Extramedullary plasmacytoma of the head and neck: A Clinicopathological study of 20 cases. *Medicine* 1982:61:317-14.
5. Wiltshaw E: The natural history of extramedullary presentation in the head and neck. *The Journal of Laryngology and Otology* 1988; 02:102-14.
6. Wiltshaw E: The natural history of extramedullary plasmacytoma and its relation to solitary myeloma of bone and myelomatosis. *Medicine* 1976;55:217-38.
7. Majumdar S, Raghavan U, Jones NS: Solitary plasmacytoma and extramedullary plasmacytoma of the paranasal sinuses and soft palate. *The Journal of Laryngology and Otology* 2002; 116:962-65.
8. Wanebo H, Geller Gerold F: Extramedullary plasmacytoma of the upper respiratory tract: Recurrence after latency of thirty-six years. *NY state Journal of medicine* 1966; 66 : 1110-13.

CASE REPORT

9. Mock PM, Neal GD, Aufdemorte TB: Immunoperoxidase characterization of the extramedullary plasmacytoma of the head and neck. *Head Neck surgery* 1987; 9:356-61.
10. Navarrete ML, Quesada P, Pellicer M, Euiz C: extramedullary nasal plasmacytoma. *The Journal of Laryngology and Otology* 1991; 105:41-43.
11. Susnerwals SS, Shanks JH, Banerjee SS, Scarffe JH, Farrington WT, Slevin JN. Extramedullary plasmacytoma of the head and neck region. Clinicopathological correlation in 25 cases. *British Journal of cancer* 1997 ; 75:921-7.
12. Kapadia SB, Barnes S, Deutsch M: Non – Hodgkin's lymphoma of the nose and paranasal sinuses. *Head Neck Surgery* 1981; 3:490-499.
13. Gromer R, Duvall A: plasmacytoma of the head and neck. *The Journal of Laryngology and Otology* 1979;93:1239-44.
14. K.A. Abou-Elhamd, I.A. Ghani, Y. Marzouk, N. Ahmed, U.M. Rashad: Extramedullary Maxillary Sinus Plasmacytoma: A case report and clinical and radiological features. *The Internet Journal of Otorhinolaryngology*. 2008 Volume 8 Number 1. DOI: 10.5580/712.
15. 15. Susnerwala SS, Shanks JH, Banerjee SS, Scarffe JH, Farrington WT, Slevin NJ. Extramedullary plasmacytoma of sthe head and neck region: clinicopathological correlation in 25 cases. *Br J Cancer*1997;75:921–927.
16. Rodriguez A, Montgomery W, Weber AL. Extramedullary laryngeal plasmacytoma. *Ann Otol Rhinol Laryngol* 1996;105:483–486.
17. Holland J, Trenker DA, Wasserman TH, Fineberg B. Plasmacytoma: treatment results and conversion to myeloma. *Cancer* 1992;69:1513–1517.
18. Bataille R, Sany J: Solitary myeloma: clinical and prognostic features of a review of 114 cases. *Cancer* 1981; 48: 845-51.
19. Arienta C, Caroli M, Ceretii L, Vllani R: Solitary plasmacytoma of the calvarium: two cases treated by operation alone. *Neurosurg* 1987; 21: 560-3.
20. Ahre A, Bjorkholm M, Osterlxorg A, Brenning G, Gahrton G, Gyllenhammar H, Holm G, Johansson B, Juliusson G, Jarnmark M, Killanader A, Lerner R, Lockner D, Nilsson B, Simonsson B, Stalfelt AM, Strander f1, Svedmyre B, Sve.dmyr E, Uden AM, Wadman B, Wedelin C, Mellsrtedt H: High doses of natural a- interferon (a-IFN) in the treatment of multiple myeloma - a pilot study from the Myeloma Group of Central Sweden (MGCS). *Eur J Haematol* 1988; 41: 123-30.
21. Mantyla R, Kinnunen J, Bohling T: Intracranial plasmacytoma: a case report *Neurorad* 196; 38(7): 646-649.
22. Vakyulenko NN, Sonina El: Pathology of the nervous system: clinicomorphologic study in multiple myeloma. *Zh Neuropatol Psikhiatr* 1986; 86: 1047-51.
23. Barrs DM, McDonald TJ, Whisnant JP: Metastatic tumors to the sphenoid sinus. *The Laryngoscope* 1979; 89: 1239-43.
24. Bellan Id Cox TA, Gascoyne RD: Parasellar syndrome caused by plasma cell leukemia. *Can J Ophthalmol* 1989; 24: 331-4.
25. Bruyn GAW Zwetsloot CP van Nieuwkoop JA, den Ottolander GJ, Padberg GW Cranial nerve palsy as the presenting feature of secondary plasma cell leukemia. *Cancer* 1987; 60: 906-9.
26. Husain MM, Metzger WS, Binet FE Multiple intraparenchymal brain plasmacytomas with spontaneous intratumora) hemorrhage. *Neurosurg* 1987; 20: 619-23.

CASE REPORT

27. Miyazawa N, Kurihara H, Kaneko M, Yamazaki H, Wakao T, Nukui H: Multiple myeloma manifesting as a solitary cranial tumour. Case report Neuro Med Chir Tokyo 1989; 29: 917-21
28. Vital A, Vital C: Amyloid neuropathy: relationship between amyloid fibrils and macrophages. Ultrastruct Pathol 1984; 7: 21-4.
29. Woodruff RK, Ireton JC: Multiple cranial nerve palsies as the presenting feature of meningeal myelomatosis. Cancer 192; 49: 1710-12.
30. Bruyn GAW Zwetsloot CP van Nieuwkoop JA, den Ottolander GJ, Padberg GW Cranial nerve palsy as the presenting feature of secondary plasma cell leukemia. Cancer 1987; 60: 906-9.
31. Thomas MG, Catherine MS: The B cell immunoproliferative disorders, including multiple myeloma and amyloidosis. In Neoplastic hematopathology. Chapter 40: 1235-1265, Daniel MK. Williams and Wilkins, 1992.
32. Konick L, Gholam-Reza H, Weiss SL, Oberley TD, Hartmann HA: Multiple myeloma with unusual intracranial manifestations. Arch Path Lab Med 1986; 110: 755-756.
33. Thomas MG, Catherine MS: The B cell immunoproliferative disorders, including multiple myeloma and amyloidosis. In Neoplastic hematopathology. Chapter 40: 1235-1265, Daniel MK. Williams and Wilkins, 1992.
34. Bellan Id Cox TA, Gascoyne RD: Parasellar syndrome caused by plasma cell leukemia. Can J Ophthalmol 1989; 24: 331-4.
35. Lambertenghi-Delilieri G, Bruno E, Cortelezzi A, Fumagalli L, Morosini A. Incidence of jaw lesion in 193 patients with multiple myeloma. Oral Surg Oral Med Oral Pathol 1988; 65: 533-537.

AUTHORS:

1. Naveen Meena
2. Bhawna Solanki
3. Rachit Harjai
4. Puneet Yadav
5. Hemant Kumar Mishra

PARTICULARS OF CONTRIBUTORS:

1. 3rd Year PG Resident, Department of Radiodiagnosis & Imaging, Mahatma Gandhi Medical College & Hospital, Jaipur.
2. 3rd year PG Resident, Department of Radiodiagnosis & Imaging, Mahatma Gandhi Medical College & Hospital, Jaipur.
3. Assistant Professor, Department of Radiodiagnosis & Imaging, Mahatma Gandhi Medical College & Hospital, Jaipur.

4. 2nd Year PG Resident, Department of Radiodiagnosis & Imaging, Mahatma Gandhi Medical College & Hospital, Jaipur.
5. Professor & HOD, Department of Radiodiagnosis & Imaging, Mahatma Gandhi Medical College & Hospital, Jaipur.

NAME ADDRESS EMAIL ID OF THE CORRESPONDING AUTHOR:

Dr. Naveen Meena,
Department of Radiology,
Mahatma Gandhi Hospital,
Sitapura, Jaipur (302022), Rajasthan.
Email – naveen921@gmail.com

Date of Submission: 29/10/2013.

Date of Peer Review: 31/10/2013.

Date of Acceptance: 12/11/2013.

Date of Publishing: 20/11/2013